

International Neuropsychiatric Disease Journal 9(2): 1-6, 2017; Article no.INDJ.32646 ISSN: 2321-7235, NLM ID: 101632319



SCIENCEDOMAIN international www.sciencedomain.org

## EEG Characterizations and Clinical Features in Sudanese Patients with Panayiotopoulos Syndrome

M. Salah Elmagzoub<sup>1</sup>, Sami F. Abdalla<sup>2\*</sup> and Hiba A. Babikir<sup>3</sup>

<sup>1</sup>Department of Neurophysiology and Neurology, Faculty of Medicine, National Ribat University, Sudan.

<sup>2</sup>Department of Medicine, Almaarefa Colleges, Saudi Arabia. <sup>3</sup>Department of Physiology, Faculty of Medicine, National Ribat University, Sudan.

## Authors' contributions

This work was carried out in collaboration between all authors. Author HAB wrote the protocol, performed the statistical analysis and managed the literature searches. Author MSE designed the study and managed the analyses of the study. Author SFA wrote the first draft of the manuscript. All authors read and approved the final manuscript.

## Article Information

DOI: 10.9734/INDJ/2017/32646 <u>Editor(s):</u> (1) Elena Cecilia Rosca, Department of Neurology, University of Medicine and Pharmacy, Romania. <u>Reviewers:</u> (1) Emmanouil Magiorkinis, Athens University Medical School, Greece. (2) Bertha Chioma Ekeh, University of Uyo Teaching Hospital, Nigeria. Complete Peer review History: <u>http://www.sciencedomain.org/review-history/19000</u>

Original Research Article

Received 7<sup>th</sup> March 2017 Accepted 2<sup>nd</sup> May 2017 Published 10<sup>th</sup> May 2017

## ABSTRACT

**Introduction:** Panayiotopoulos syndrome (PS) is an age-related, and a relatively frequent benign epileptic syndrome, characterised by predominantly autonomic symptoms and/or simple motor focal seizures followed, or not, by impairment of consciousness. Interictal electroencephalograph (EEG) shows occipital spikes, although multifocal spikes with high amplitude sharp-slow wave complexes at various locations can be present.PS mimics gastroenteritis, encephalitis, syncope, migraine, sleep disorders or metabolic diseases.

**Aim:** The aim was to characterise the EEG waves among Sudanese patients with PS, presented at the EEG unit of The National Ribat University, and El magzoub neurosciences center.

**Patients and Methods:** Out of 4319 abnormal EEGs and based on the classical EEG findings and clinical presentations, the EEG of patients suggestive of PS were identified.

**Results:** EEG findings of patients with PS in the study agree with classical international studies, as they were clustering of sharp and slow waves, sometimes associated with brain spiking, but usually shifting from one region to the other with dominant occipital paroxysms of sharp and slow waves.

GIT upsets were the cardinal autonomic features; abdominal pain and vomiting were constant symptoms in most of the patients. Past history of febrile convulsions was positive in more than one-fourth of patients. All patients experienced febrile convulsions and this may be the main cause of seeking medical advice.

**Conclusion:** The results indicate that Panayiotopoulos syndrome in Sudanese children is not uncommon; moreover, the under diagnosis appears to be high. The classical autonomic manifestations and EEG features of Panayiotopoulos syndrome were well defined in Sudanese patients. EEG shows occipital or extra-occipital abnormalities.

Keywords: PS (Panayiotopoulos syndrome); EEGs (electroencephalograph).

## 1. INTRODUCTION

Epilepsy has been revised and redefined in 2005 theoretically as disorder of the brain characterized by an enduring predisposition to generate epileptic seizure, and practically has been defined by; At least two unprovoked (or reflex) seizures, occurring more than 24 hours apart, or one unprovoked (or reflex) seizure and the probability of further seizures similar to general recurrence risk (at least 60%) after two unprovoked seizures, occurring over the next 10 years, or when diagnosed epileptic syndrome [1]. In 2014 theses new definitions had been announced by Task Force of the Executive Committee of the International League Against Epilepsy (ILAE) [1].

PS was first described by Panayiotopoulos through a 30-year prospective study, and defined as autonomic seizures specific to childhood [2,3]. Despite its dramatic and lengthy manifestations, PS is often misdiagnosed. The main reason for this is that emetic and other autonomic manifestations are not recognised as seizure events. Our aim was to detect the prevalence of PS among patients with abnormal EEGs presented to our clinics.

## **1.2 Definition and Presentation**

In a recent expert consensus PS was defined as "a benign age-related focal seizure disorder occurring in early and mid-childhood. is characterised bv seizures. often It with predominantly prolonged, autonomic symptoms, and by an EEG that shows shifting and/or multiple foci, often with occipital predominance [3]. Autonomic seizures and autonomic status epilepticus with ictal emesis are the cardinal manifestations of PS. Autonomic seizures are epileptic attacks that start or entirely manifest with ictal autonomic disturbances that may be objective, subjective, or both that occur in children with normal development [4,5].

### 1.3 Importance of EEG in Diagnosis of Ps

The EEG is the most useful diagnostic test. The results of all other investigations are normal. [6]. The EEG in PS commonly (90%) reveals transient focal EEG abnormalities of sharp waves that occur in children with or without epileptic seizures and disappear in the late teenage multifocal functional spikes that are accentuated by sleep, [6-11]. In PS, functional spikes appear in many brain locations, often shifting from one to another region in series of EEGs. Occipital spikes predominate, in two-thirds of the patients [12]. Results of a single routine EEG may be normal in 10% of patients, which should prompt a request for a sleep EEG. The frequency, location, and persistence of spikes do not determine clinical manifestations, duration, severity and frequency of seizures, or prognosis [12]. The dipole analysis and magnetoencephalography showed the multifocal nature of epileptogenicity in PS [13,14]. Ictal video-EEG has unequivocally documented the epileptic nature of the autonomic manifestations in PS [15-17]. These may start long after the onset of the electrical ictal discharge and manifest with tachycardia, breathing irregularities, coughing, or emesis, which would be impossible to consider as seizure events without EEG [15-17]. Other recognisable conventional seizure symptoms such as convulsions appear later in the ictal phase or may not appear at all. The electrical onset of the ictal EEG paroxysms is more often posterior than anterior, with right or left lateralization [15-17]. It is not surprising if we expect that the PS is easy to be missed as a non-specific GIT diseases which are common during childhood, thus we re-examined the EEGs of any patients presented to the EEG Unit of National Ribat University and El magzoub Neurosciences Center with autonomic features and had abnormal EEGs.

Elmagzoub et al.; INDJ, 9(2): 1-6, 2017; Article no.INDJ.32646

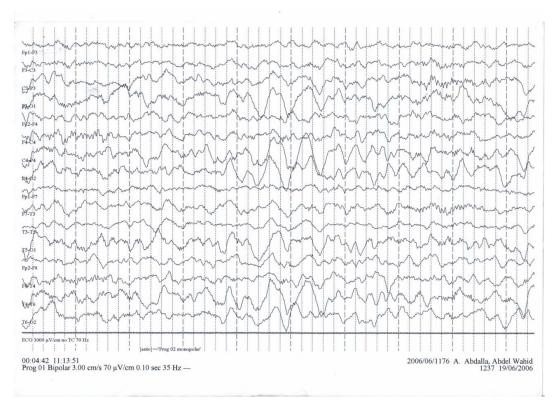

Fig. 1. Transient paroxysms of sharp and slow waves with Occipital predominance in a Sudanese child with PS

## 2. MATERIALS AND METHODS

#### It is a retrospective and cross-sectional study from March 2003 to May 2014 (eleven years) carried on the EEG Unit, of the Ribat University and El magzoub Neurosciences Center located in Khartoum, that usually received EEG requests for patients from all over Sudan. The study included7273 (4319 had abnormal EEGs) patients. The EEGs interpretation was done by a team consisted of the three authors (an experienced neurologist and neurophysiologist, PhD, and MSs candidates). The EEG machines that have been used in both centres, throughout the research period, were of the same model, they were Medtronic.

## 2.1 Inclusion Criteria

The population of the study included all Sudanese patients presented to the EEG Unit of the Ribat University and El magzoub Neurosciences, and had abnormal EEG, history of convulsions and or frequent GIT symptoms as nausea and vomiting.

#### 2.2 Exclusion Criteria

We excluded from the study any patient fulfilled the inclusion criteria, but his referring record, or clinical examination revealed evidence of neurological deficit and /or had abnormal MRI.

#### 3. RESULTS

During the period of the study, the two centres received 7273 patients, their EEGs were reexamined; 4319 were found to have abnormal EEGs, and 2954 had normal EEGs. Based on the definitive, "classic" characteristic of Panayiotopoulos Syndromes' EEG findings, forty-five patients with PS have been diagnosed (Fig. 1), representing an overall prevalence of 1.04%, among all abnormal EEGs in the study, as shown in (Table 1). The females Sudanese patients with PS were 26 (57.8%) while the males were 19 (42.2%), illustrated by Fig. 2.

Table 3 showed that; the mean age for Sudanese patients with PS was almost 8 years old, 70% of them their ages were between 5-12 years, lessened to 8.8% for patients who their aged less than 12 years. All the different EEGs which have been characterized in PS were seen in our study. The classical occipital paroxysms of sharp and slow waves were detected in all our patients. Clusters of epileptogenic sharp and slow waves with occasional spikes shifting from one region to the other characterized many EEGs. In many patients these occipital sharp and slow waves were concomitant with secondary generalised seizure discharges of polyspikes clusters (Table 4). All the patients were referred for EEG because of convulsions. History showed that all of them experienced nausea and vomiting, while 80% had bouts of diarrhoea. Abdominal pain was one of the cardinal features in 73.3% of patients. Past history of febrile convulsions was positive in 26.7% of all patients (Table 5).

#### Table 1. Distribution of patients according to EEG findings presented to both centres

The EEG center	The abnormal EEGs	The normal EEGs
The Ribat	2063	1460
University	(58.56%)	(41.44%)
El magzoub	2256	1494
Neurosciences	(60.2%)	(38.8%)
Total	4319	2954

# Table 2. Prevalence of PS in patients with abnormal EEGs

Center	Patients with abnormal EEGs	Patients with PS
National Ribat University	2063	20 (1%)
El magzoub Neurosciences Center	2256	25(1.1%)
Total	4319	45 (1.04%)

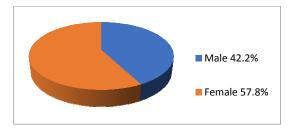

Fig. 2. Gender distribution of patients with PS

Elmagzoub et al.; INDJ, 9(2): 1-6, 2017; Article no.INDJ.32646

#### Table 3. The age (mean, number and percentage) distribution among Sudanese patients with PS

7	
1	15.6
20	44.4
14	31.1
4	8.9
45	100.0
	14 4

The mean age of onset = 7.93 years

#### Table 4. The characterizations and frequency of different EEG findings in Sudanese patients with PS

EEG findings	Numbers of patients	Percentage
Occipital paroxysms of sharp and slow waves	45	100%
Clusters of epileptogenic sharp and slow waves with occasional spikes shifting from one region to the other, with evident occipital sharp and slow waves	18	40%
Occipital sharp and slow waves with secondary generalised seizure discharges	34	75%
Clusters of polyspikes with dominant occipital sharp and slow waves	7	15.6%
Normal alpha background	11	25%
Response to hyperventilation	35	77.8%

## 4. DISCUSSION

We showed that PS is seen in Sudanese children since we found EEGs with features of PS in 45(1.04%) of children with clinical features and abnormal EEGs. The classical features were seen in all the 45(100% of the patients). This is not surprising because it is known that the EEG of 90% of patients with PS shows sharp waves that appear in childhood with or without epileptic seizures and disappear in the late teenage (6-8). The multifocal epileptogenesis consists of paroxysms of transient polyspikes and slow waves in the EEG were detected in all our with occipital predominance, this patients. multifocal epileptogenesis accorded with

Panaviotopoulos and Sugita [15,18] observations and the occipital predominance partially agreed with Covanis findings, as he observed in twothirds of his patients with PS [19]. Furthermore, extra-occipital epileptogenic spikes shifting from one region to another have been observed in EEGs of many Sudanese patients. This multifocality may be the explanation for the successions of different autonomic symptoms and their synchronicity may be the trigger for convulsions. The GIT symptoms particularly nausea and vomiting were the cardinal autonomic manifestations in all Sudanese patients and all of them developed convulsions which were the actual cause for their seeking medical care. In general, some of the patients with PS have normal EEGs [2], but it wasn't the case in our study as the abnormality in the EEG was the essential including criterion. In the same line with Panyiotopolous and Covanis outcomes [20.21], the extra-occipital epileptogenic spikes shifting from one region to another have been observed in EEGs of many Sudanese patients. Lada et al found nausea and vomiting were the main autonomic symptoms 80% and 86% respectively, consistent with our finding, but Linda observed convulsions only in 50% of patients [22]. It is worthy of note that all our patients presented after they had convulsions with a consequent request of EEG investigation. This means that the 45 cases we found may be the tip of the iceberg. The inference is that there are some unrecognized cases with a high level of misdiagnosis. We therefore recommend that all Sudanese children with the classical clinical features of nausea and vomiting especially when persistent should have an EEG carried out even when they don't have convulsions.

Table 5. The clinical features of PS among Sudanese patients

Clinical feature	Number	Percentage
Convulsions	45	100%
Nausea	45	100%
Vomiting	45	100%
Abdominal pain	33	73.3%
Diarrhoea	36	80%
History of febrile convulsions	12	26.7%

## **5. CONCLUSION**

PS is not uncommon in Sudanese children. All our patients had the classical EEG features of occipital and extra-occipital shifting slow spikes There is therefore a need for a high index of Elmagzoub et al.; INDJ, 9(2): 1-6, 2017; Article no.INDJ.32646

suspicion in all Sudanese children with the clinical features in order to increase the diagnosis.

## CONSENT

It is not applicable. The consent is not applicable as the research is a retrospective study.

## ETHICAL APPROVAL

The ethical approval was obtained from the ethical and clinical research committee – faculty of medicine-National Ribat University.

## **COMPETING INTERESTS**

Authors have declared that no competing interests exist.

## REFERENCES

- 1. Robert Fisher S, Carlos Acevedo, et al. A practical clinical definition of epilepsy. Epilepsia. 2014;55:461-626.
- Yoshinaga H, Koutroumanidis M, Kobayashi K, et al. EEG dipole characteristics in Panayiotopoulos syndrome. Epilepsia. 2006;47:781–787.
- 3. Gastaut H. A new type of epilepsy: Benign partial epilepsy of childhood with occipital spike-waves. Clin Electroencephalogr. 1982;13:13–22.
- Panayiotopoulos CP. Benign childhood epilepsy with occipital paroxysms: A 15year prospective study. Ann Neurol. 1989;26:51–56.
- Panayiotopoulos CP. Extraoccipital benign childhood partial seizures with ictal vomiting and excellent prognosis. J Neurol Neurosurg Psychiatr. 1999;66:82–85.
- Ferrie CD. Nonconvulsive status epilepticus in the benign focal epilepsies of childhood with particular reference to autonomic status epilepticus in Panayiotopoulos syndrome. Epileptic Disord. 2005;7:291–293.
- Koutroumanidis M. Panayiotopoulos syndrome: A common benign but underdiagnosed and unexplored early childhood seizure syndrome [editorial]. BMJ. 2002;324:1228–1229.
- Ferrie C, Caraballo R, Covanis A, et al. Panayiotopoulos syndrome: A consensus view. Dev Med Child Neurol. 2006;48: 236–240.

- 9. Panayiotopoulos CP. Panayiotopoulos syndrome: A common and benign childhood epileptic syndrome. London, United Kingdom: John Libbey & Company; 2002.
- 10. Panayiotopoulos CP. Vomiting as an ictal manifestation of epileptic seizures and syndromes. J NeurolNeurosurg Psychiatr. 1988;51:1448-1451.
- 11. Verrotti A, Salladini C, Trotta Det al. Ictal cardiorespiratory arrest in panayiotopoulos syndrome. Neurology. 2005;64:1816-1817.
- Lada C, Skiadas K, Theodorou V, Loli N, Covanis A. A study of 43 patients with panayiotopoulos syndrome, a common and benign childhood seizure susceptibility. Epilepsia. 2003;44(1):81-8.
- Sanders S, Rowlinson S, Manidakis I, et al. The contribution of the EEG technologists in the diagnosis of panayiotopoulos syndrome (susceptibility to early onset benign childhood autonomic seizures). Seizure. 2004;13:565–573.
- Gibbs EL, Gillen HW, Gibbs FA. Disappearance and migration of epileptic foci in childhood. AMA Am J Dis Child. 1954;88:596–603.
- Sugita K, Kato Y, Sugita K, Kato M, Tanaka Y. Magnetoencephalographic analysis in children with Panayiotopoulos syndrome. J Child Neurol. 2005;20:616– 618.
- 16. Demirbilek V, Dervent A. Panayiotopoulos syndrome: Video-EEG illustration of a

typical seizure. Epileptic Disord. 2004;6: 121–124.

- Koutroumanidis M, Rowlinson S, Sanders S. Recurrent autonomic status epilepticus in panayiotopoulos syndrome: Video/ EEG studies. Epilepsy Behav. 2005;7:543–547.
- Kanazawa O, Tohyama J, Akasaka N, et al. A magnetoencephalographic study of patients with panayiotopoulos syndrome. Epilepsia. 2005;46:1106-1113.
- Covanis A, Lada C, Skiadas K. Children with rolandic spikes and ictus emeticus: rolandic epilepsy or panayiotopoulos Syndrome? Epileptic Disord. 2003;5:139-143.
- 20. Covanis A, Ferrie CD, Koutroumanidis MOauni Panayiotopoulos Η, CP. Panayiotopoulos syndrome and Gastaut type idiopathic childhood occipital epilepsy. In: Roger J, Bureau M, Dravet C, Genton P, Tassinari CA, Wolf P, eds. Epileptic Syndromes in Infancy, Childhood and Adolescence. 4<sup>th</sup> ed (with video). Montrouge, France: John LibbeyEurotext; 2005:227-253.
- 21. Panayiotopoulos CP. Autonomic seizures and autonomic status epilepticus peculiar to childhood: Diagnosis and management. Epilepsy Behav. 2004;5:286–295.
- 22. Panayiotopoulos syndrome: A case series from Turkey. Epilepsy Behav. 2014;36:24-32.

© 2017 Elmagzoub et al.; This is an Open Access article distributed under the terms of the Creative Commons Attribution License (http://creativecommons.org/licenses/by/4.0), which permits unrestricted use, distribution, and reproduction in any medium, provided the original work is properly cited.

Peer-review history: The peer review history for this paper can be accessed here: http://sciencedomain.org/review-history/19000