

Journal of Pharmaceutical Research International

33(59B): 571-576, 2021; Article no.JPRI.77206 ISSN: 2456-9119 (Past name: British Journal of Pharmaceutical Research, Past ISSN: 2231-2919, NLM ID: 101631759)

Advanced Collateral Physiotherapy Management for Pneumothorax Following Dengue Encephalitis: A Case Study

Abhishek Gujar^a, Vishnu Vardhan^{a*}, Moli Jai Jain^a, Vaishnavi Yadav^a, Rashmi Walke^a, Pallavi Bhakaney^a and Ruhi Kumbhare^a

^a Department of Cardio Respiratory Physiotherapy, Ravi Nair Physiotherapy College, Sawangi (Meghe), Wardha, Maharashtra, India.

Authors' contributions

This work was carried out in collaboration among all authors. All authors read and approved the final manuscript.

Article Information

DOI: 10.9734/JPRI/2021/v33i59B34416

Open Peer Review History:

This journal follows the Advanced Open Peer Review policy. Identity of the Reviewers, Editor(s) and additional Reviewers, peer review comments, different versions of the manuscript, comments of the editors, etc are available here: https://www.sdiarticle5.com/review-history/77206

Case Study

Received 01 October 2021 Accepted 04 December 2021 Published 18 December 2021

ABSTRACT

Dengue fever is a mosquito-borne sickness that has become a serious international public health issue in recent years. A 54 years old male patient, farmer by occupation came to rural hospital on 10^{TH} September 2021 with complaint of fever associated with chills and rigors, slurring of speech 2 days back and 2 episodes of generalized tonic clonic seizures. Dengue was confirmed by the non-structural protein 1 (NS₁) antigen and immunoglobulin M (IgM) antibody test. Radiological investigations revealed encephalitis and pneumothoraxfor which medical management along with inter costal drainage and collateral physiotherapeutic rehabilitation was administered. The goals of the physiotherapy rehabilitation were to reduce bronchospasm, to clear secretions lung fields, to regain full expansion of lungs and best possible functional recovery. Physiotherapy management has shown satisfactory results in regaining pulmonary function. After the completion of the treatment the patient gained maximum re-expansion of the lungs, had no breathing difficulties, the lungs were clear of sputum and was functionally independent.

Keywords: Dengue; dengue encephalitis; respiratory physiotherapy; rehabilitation.

*Corresponding author: E-mail: vishnudiwakarpt@gmail.com;

ABBREVIATIONS

ICU	: Intensive Care unit
СТ	: Computed Topography
MWT	: Minute walk test
NPRS	: Numerical Pain Rating Scale
PR	: Pulse rate
RR	: Respiratory rate
RPE	: Rate of perceived exertion

1. INTRODUCTION

Dengue fever is a mosquito-borne sickness that has become a serious international public health issue in recent years [1]. Dengue encephalitis is a distinct condition caused by the dengue virus infiltrating directly into neurons [2]. Dengue virus antigen also found in alveolar lining cells of the lung. Increased permeability of the alveolar-capillary membrane results in edema in the alveoli and interstitial spaces which leads to pulmonary dysfunction.Patients with dengue fever have been documented to have a wide range of respiratory symptoms; the initial symptoms are usually mild to moderate and involve the upper airway [3]. We report a case of dengue patient who develops encephalitis and pneumothorax who underwent medical management along with inter costal drainage and collateral physiotherapeutic rehabilitation.

For pneumothorax, intercostal drainage tube insertion remains the management along with chemotherapy.Intercostal antimicrobial tube drainage is used for this purpose to collect the fluid, blood, and air, allowing the underlying lung to expand. It is a flexible plastic tube that is introduced into the pleural space through the chest wall. Increased respiratory demands, such as increased breathing rate, reduced chest expansion, and dyspnea, arise from the buildup of air [4]. Physiotherapy exercises i.e. breathing exercises are suggested as they maintain chest expansion, decrease dyspnea and assist drainage of fluid [5]. Physiotherapists aim to improve ventilation for people with respiratory disease, and approach this using a variety of techniques. The goals of the treatment were to reduce bronchospasm, to clear secretions lung fields, to regain full expansion of lungs and best possible functional recovery. The aim of this case report is to assess the effect of physiotherapy as an adjuvant for pneumothorax following dengue encephalitis.

2. PATIENT INFORMATION

A 54 years old male patient, farmer by occupation came to the rural hospital on 10^{TH} September 2021 with complaint of fever associated with chills and rigors, slurring of speech 2 days back and 2 episodes of generalized tonic clonic seizures. He was a known case of systemic hypertension and on Telmisartan medication since 6 years. Patient was assessed in the casualty and Rapid antigen test done and patient was shifted to medicine ICU. Following admission lab investigations were done. Dengue was confirmed by the nonprotein (NS₁) structural 1 antigen and immunoglobulin M (IgM) antibody test. In view of low platelet counts, patient was transfused with 3 units of random donor platelets. Chest X-ray findings revealed Left-sided pneumothorax for which respiratory physician call was given, they advised inter costal drainage tube insertion on left side. Physiotherapy call was given to improve lung compliance and maintain bronchial hygiene. During hospital stay, patient's oxygen support from high flow was tapered and patient was taken 10L O₂ per minute and then on 4 Loxygen via nasal prongs.

Chart 1. Timeline

Date of admission	10/09/2021
Date of Physiotherapy Rehabilitation	12/09/2021
Date of discharge	26/09/2021
Date of Follow up	10/10/2021

2.1 Clinical Evaluation

The patient was conscious and oriented, lying in the supine position. On initial examination, the patient was afebrile and pulse rate was 110 beats per minute, respiratory rate was 20 breaths per minute, blood pressure was 129/89 mm Hg and SpO₂- 97% on 14 liter O₂perminute. On inspection chest movements were bilateral symmetrical, the breathing pattern was abdomino-thoracic type. Bilateral pedal edema was present. On numerical pain rating scale patient gives the rating of 5/10 during rest and 8/10 during activity over left chest region. On auscultation bilateral crepitation was heard and reduced air entry on left side. There is hyper resonance note on chest percussion.

2.2 Diagnostic Assessment and Evaluation

CT brain plain done shows ill-defined subtle hypo density in the bilateral occipital regions and cerebellar hemispheres. High resolution computed topography of thorax revealed leftsided pneumothorax causing passive atelectasis of left upper lobe.

2.3 Therapeutic Intervention

Medical management along with oxygen therapy was started with adequate fluid intake by saline. Physiotherapy treatment was started. Patient care givers were educated and train about importance of positioning and bed mobility. Active assisted range of motion exercises were given to the patient 10 repetition 3 times per day for bilateral upper and lower limb to maintain the joint and connective tissues mobility, maintain the mechanical elasticity of the muscle, assist the circulation and the vascular dynamics, maintain the patient's awareness of movement and to perceive the memory of movements patterns by stimulating the receptors of kinesthetic sense.

The goals of cardiovascular and pulmonary physiotherapy was to prevent the airway obstruction, to re-inflate atelectasis lung areas, improve distribution of ventilation, increase oxygenation maintain airway clearance and enhance overall wellbeing. The postural drainage followed by chest physiotherapy was given 2 times a day to drain the accumulation of the pulmonary secretion, the breathing exercises in which the segmental, diaphragmatic and pursed lip breathing are done 10 repetition 3 times per day.

During 2nd week the patient was on 4 L O2 min via nasal prongs, the intercostal drainage tube was removed and patient vitals were stabled.To reduce work of breathing, body positioning like sitting (with thorax angulation >30° from the horizontal plane) [6] were taught, breathing control exercises and Jacobson relaxation technique were incorporated to the existing management. In order to improve ventilation. thoracic expansion exercise, active cycle of breathing technique was given twice a day along with Incentive Spirometer. To maintain muscle and joint integrity and strength, progressive resisted exercise was incorporated 10 repetitions twice a day with half litre water bottle soon progressed to 1 litre. At the end of week, the patient's general condition was improved gradually, mild exercise training was started maintaining 3-4 on Borg's scale which includes standing, marching exercises and progressive in ward ambulation with vitals monitoring.

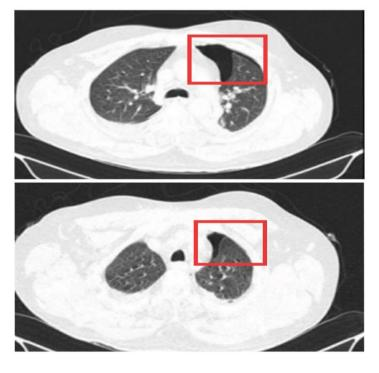

Fig. 1. Shows high resolution computed topography thorax findings which revealed left sided pneumothorax causing passive atelectasis of left upper lobe

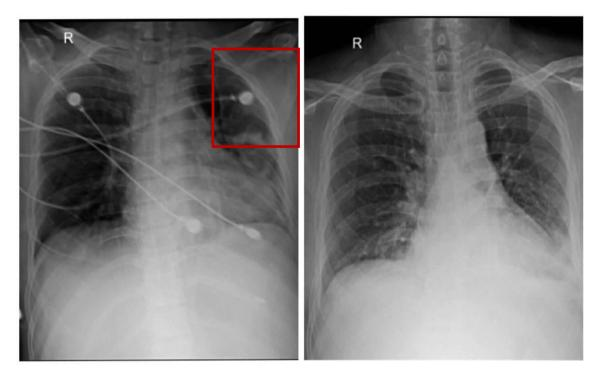

Fig. 2. Pre-rehabilitation (12/09/2021) and Post Rehabilitation Chest X-ray (24/09/2021)

2.4 Follow-Up and Outcomes

Pre and Post rehabilitation outcome variables such as 6 MWT along with vitals and rate of perceived exertion (RPE) level using Borg's scale showed improvement in the walking distance in week 2 and decrease in the perception of difficulty in breathing [Table 2].Physiotherapy was given to patient for 2 weeks: each day consisted of 20 to 30 minutes session in which the above mentioned treatment was provided. Physiotherapy management has shown satisfactory results in regaining pulmonary function. After the completion of the treatment the patient gained maximum re-expansion of the lungs, had no breathing difficulties, the lungs were clear of sputum and was functionally independent.

3. DISCUSSION

This case report demonstrated the effect of physiotherapy as an adjunct for the treatment of

Pneumothorax following Dengue encephalitis along with medical management.Respiratory physiotherapy has a wide range of applications; its goals are both preventative and therapeutic. The procedure is used as a preventative measure in all patients who are confined to bed and are at danger of bronchial blockage or ventilatory failure, especially those who have had a major operation or are traumatized. It is an essential part of the overall treatment plan of various clinical symptoms for respiratory conditions. It is a multidisciplinary approach for patients with respiratory conditions which have often decreased their overall physical activities [7,8]. The early approach of rehabilitation may act as a preventive measure for associated disuse syndrome making physiotherapy a potentially important aspect of treatment in consideration the patient's prognoses and times under hospitalization. Also, physical therapy has shown promising effects in facilitating patient's discharge by adding functional recovery including patient ambulation [9].

Outcome measures	Pre rehabilitation	WEEK 1	WEEK 2		
Numerical Pain Rating	5/10 on rest	2/10 on rest	No pain on rest		
Scale (NPRS)	8/10 on activity	5/10 on activity	3/10 on activity		
Functional independence measure Score	Maximal assistance	Moderate assistance	Minimal assistance		

Table 1. Showing Outcome Measures

6 minute walk distance test	Pre- Vitals				Post-V	Post-Vitals			Recovery					
	PR	RR	SPO ₂	RPE	PR	RR	SPO ₂	RPE	PR	RR	SPO ₂	RPE		
Week 1	95	15	95%	0	110	18	95%	3	95	15	98%	0		
(210 meters with 4 pause interval)									(After 3 minutes of rest)					
Week 2 (350 meters)	88	17	98%	0	126	24	92%	4	89 (After	18 3 minutes	98% s of rest)	0		

Table 2. Showing distance walked and vitals response during 6 MWT

4. CONCLUSION

The aim of physiotherapy was to return the patient to his best possible-functional recovery. Well monitored in-patient physiotherapy management shows brilliant results in bettering the lung function, quality of life, inducing relaxation and early return to pre-disease life in our patient.

CONSENT

A proper informed consent was taken from the patient prior.

ETHICAL APPROVAL

As per international standard or university standard written ethical approval has been collected and preserved by the author(s).

COMPETING INTERESTS

Authors have declared that no competing interests exist.

REFERENCES

- A study to assess pulmonary manifestations among dengue patients | International Journal of Health and Clinical Research [Internet]. [cited 2021 Nov 3]. Available: https://ijhcr.com/index.php/ijhcr/article/view /417
 Barawaka K, Bravag B, Wagh A, Dala S
- Borawake K, Prayag P, Wagh A, Dole S. Dengue encephalitis. Indian J Crit Care Med. 2011; 15(3):190–3.
- 3. Lum LCS, Thong MK, Cheah YK, Lam SK. Dengue-associated adult respiratory

distress syndrome. Annals of Tropical Paediatrics. 1995;15(4):335–9.

- Garrod R, Lasserson T. Role of physiotherapy in the management of chronic lung diseases: An overview of systematic reviews. Respiratory Medicine. 2007;101(12):2429–36.
- 5. Yadav V, Naqvi WM. Burhani Τ. Pandemics and physiotherapy: An overview of the role of the physiotherapists in restoring functions and quality of life. International Journal of Research in Pharmaceutical Sciences [Internet]; 2020; 11(1).

[cited 2021 Jun 14]

Available:https://covid19.elsevierpure.com/ en/publications/pandemics-and-

physiotherapy-an-overview-of-the-role-of-the-physio

- Mezidi M, Guérin C. Effects of patient positioning on respiratory mechanics in mechanically ventilated ICU patients. Ann Transl Med. 2018;6(19):384.
- Current devices of respiratory physiotherapy - PubMed [Internet]. [cited 2021 Oct 30]. Available from: https://pubmed.ncbi.nlm.nih.gov/19158964/
- Saifee SS, yadav* V, Jain M, Kulkarni CA, Naqvi WM. A Comprehensive Pulmonary Rehabilitation Program for the Management of Post- Tuberculosis Pneumothorax: A Case Study. 1 [Internet]. 2021;27(3). [cited 2021 Aug 3];

Available:https://jmpas.com/abstract/551

9. Aepli R. [The role of respiratory physiotherapy in an intensive care unit]. Schweiz Med Wochenschr. 1979;109(40): 1518–22.

© 2021 Gujar et al.; This is an Open Access article distributed under the terms of the Creative Commons Attribution License (http://creativecommons.org/licenses/by/4.0), which permits unrestricted use, distribution, and reproduction in any medium, provided the original work is properly cited.

Peer-review history: The peer review history for this paper can be accessed here: https://www.sdiarticle5.com/review-history/77206